

Stray Dogs Internal Parasites from Baquba City , Diyala Province, Iraq

Raad Hammodi Hasson *College of Veterinary Medicine, University of Diyala . Iraq. E. mail:rhrh52 @ yahoo.com

Summary

The survey was done in order to investigate the prevalence of internal parasites in the intestines of dogs in Diyala province during the period from February to April 2013. A total of 30 stray dog's fecal samples from 5 different areas in Diyala province were collected ; examined by the flotation technique , sedimentation technique and direct smear .The total prevalence was 16.66% .The parasites eggs isolated were Dipylipidium caninum , Toxocara spp. , Isospora spp., Teania spp. , Mesocestoides spp. and Echinococcus spp. with different percentages. Proportion of infection was higher in young dogs $6 \ge$ months old 13.33%, than older dogs those of $12 \ge$ months old 3.33%.

Introduction

Canine parasites exist internally and externally, Many are species specific and exist only on the dog, Intestinal parasitism exists in all ages of dogs with the greatest frequency in puppies, Types and incidence of prasitism varies with geographic regions, Additionally, age and immune status are significant factors influencing gastrointestinal (GI) parasitism (Seah *etal.*,1975).

Intestinal parasites are among the most common pathogenic agents encountered by Veterinarians dedicated to companion animals and they constitute one of the main causes of mortality in dogs (Beaver *etal.*, 1984; Bowman 2009).

Dogs are the definitive hosts to a number of helminthes, which can result in significant health problems as well as financial problems efficiency losses globally (Dalimi and Mobedi 1992). More importantly, some dog general ill-health, In dogs gastrointestinal helminthes exert serious problems resulting in lowered resistance to infectious disease, retarded growth, reduced work efficiency and general ill-health. Intestinal parasites in dogs may result in clinical signs such as vomiting, diarrhea, anemia, anorexia, dermatitis and loss of condition (Urquhart etal., 1996).

Dipylidium caninum and Taenia pisiformis are the common tapeworms of dogs, They are passed to the dog by ingestion of the intermediate host of the tapeworm, The flea is the intermediate host of Dipylidium and rabbits and rodents are the intermediate host for Taenia, Dogs ingest the intermediate host and release the intermediate stage of the tapeworm into the GI of the final canine host where the parasite matures to an adult in the small bowel (Beugnet etal., 2000).

The importance of Taeniidae specifically Echinococcus in human 'Human alveolar echinococcosis' (AE), a hepatic disorder that resembles liver cancer, is a highly aggressive and lethal zoonotic infection caused by the larval stage of the fox tapeworm and on the other hand Young children are mostly at risk of acquiring the infection due to their close association with dogs and cats. The two major species of medical and public health importance are *Echinococcus granulosus* and *Echinococcus multilocularis*, which cause cystic Echinococcosis (CE) and alveolar Echinococcosis (AE), respectively. Human hydatid cyst is the most common presentation and probably accounts for more than 95% of the estimated 3 million global cases. Human AE causes approximately 0.3–0.5 million cases (all in the Northern Hemisphere) annually (Zhang *etal.*, 2008) .

Dipylidiasis is a zoonotic parasitic infestation caused by the dog tapeworm *Dipylidium caninum*. We report a rare case of *Dipylidium caninum* infection in a 4 year old male child (Narasimham *etal.*, 2013) ; Evidence suggests that this infection is more prevalent than the few published reports indicate. Human dipylidiasis (dog tapeworm infection) in the United States (Jerrold 1962) .

Toxocariasis results from zoonotic transmission of the roundworms, *Toxocara canis* and *T. cati* from dogs and cats, respectively. Infection occurs when humans accidentally ingest the microscopic, oval and thick-shelled- embryonated eggs (shed in dog and cat feces) containing *Toxocara* larvae by hand-to-mouth contact. Children are particularly prone to infection because they are exposed to the eggs on sandboxes and playgrounds contaminated with dog and cat feces.. There are two "classical" clinical syndromes resulting from infection (Despommier 2003; *Sharghi etal.*,2000). Visceral larva migrans occurs most commonly in young children and results in hepatitis and pneumonitis as the larvae migrate through the liver and lungs, respectively. The full clinical presentation of toxocariasis includes hepatomegaly and pulmonary infiltrates or nodules accompanied by cough, wheezing, eosinophilia, lymphadenopathy, and fever. Larval entry into the central nervous system can also result in meningoencephalitis and cerebritis manifesting as seizures (Hotez 1993; Marx *etal.*, 2007). Ocular larva migrans occurs more frequently in older children and adolescents and may result from the migration



of even a single larva in the eye. The resulting inflammation presents clinically as either a granuloma or a granulomatous larval track in the retina or as a condition of the vitreous that resembles endophthalmitis (Stewart *etal.*, 2005; Good *etal.*, 2004). Neither visceral larva migrans nor ocular larva migrans are considered common conditions, although the incidence of the former has not been determined and it has been estimated at just under 1 per 10,000 annually for the ocular form (Good *etal.*, 2004).

Strongyloides is a genus containing some 50 species of obligate gastrointestinal parasites of vertebrates (Speare 1989). Intestinal threadworm Strongyloides stercoralis is a parasite of dog, cat and primates that occurs worldwide being most prevalent in tropical and subtropical countries. Strongyloides species of veterinary importance include a species infecting horse (S. westerii), cattle (S. papillosus) and swine (S. ransomi). These parasites are pathogens for young animals. In light infections, animals show no clinical signs. Strongyloides stercoralis infection in a Finnish kennel (Kati etal., 2007).

Though the complete life cycle of Mesocestoides spp. is not well known, it appears to require two intermediate hosts. The first being oribatid mites, and the second being certain amphibians, reptiles or small mammals who carry the invasive larval stage (tetrathyridium) mainly in the liver (Egur'a-Aguilara *etal.*, 2005).

Materials and Methods

Fecal samples were calculated from 30 dogs of both sexes , the ages of 11 dogs are \geq 6 months old and the remaining 19 dogs are \geq 12 months old . Fecal samples were collected directly from rectum of dogs with the help of finger using plastic gloves and putting in the formaldehyde (10%) and stored refrigerated , Direct smear method , sedimentation method and salt floatation technique (Urquhart *etal.*, 1996 ; Zeibig 1997) .

Results

A total of 30 dogs of both sexes from different areas at ages ≥ 6 -12 months years old were examined showed the following results in the table (1):

Table (1) show no. of dogs examined, positive cases, areas ages.

| Area | No.Dogs examined | No.positive | |
|-----------|------------------|-------------|----------|
| | | ≥ 6 mon. | ≥12 mon. |
| Khalis | 4 | 1 | 0 |
| | 8 | 0 | 1 |
| Baquba | 7 | 2 | 0 |
| Kanaan | 5 | 0 | 0 |
| Bany Saad | 6 | 1 | 0 |

⁵ dogs were found infected with total prevalence of 16.66%., Proportion of infection is more in young dogs \geq 6 months old 13.33%, than older dogs those of \geq 12 months old 3.33%, table (1).

From 5 areas of the Diyala province $\,$, Baquba city was highly infected $\,$ 6.66%with the dogs parasites ,table (1).



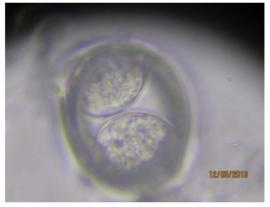

Fig.(2) Isospra spp.egg.

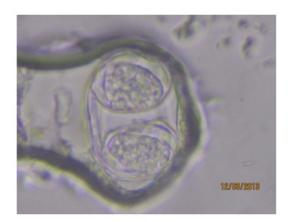

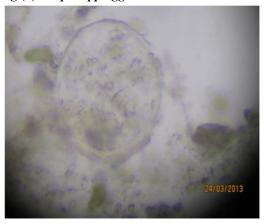

Fig.(3) Dipylipidum caninum egg.

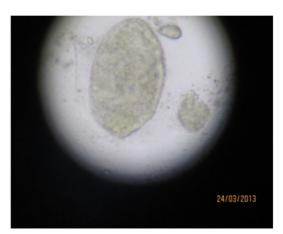

Fig. (4) Mesocestoides spp.egg

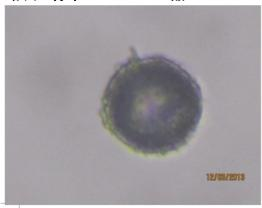

Fig.(1) Toxocara spp. Egg

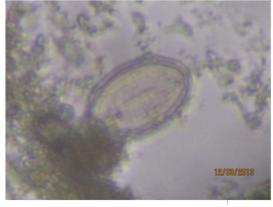

Fig.(5) Strongyloides spp. egg.

Diagnosis of eggs parasites were comprises following species, *Toxocara spp.* Fig.(1), *Isospra spp.* Fig.(2), *Dipylipidum caninum* Fig.(3), *Mesocestoides spp.* Fig.(4), *Strongyloides stercoralis* Fig.(5) *Taenia spp.* and *Echinococcus spp.*

The no. and % of dogs infected with various parasites as revealed in table (2), showed that *Dipylipidum caninum* had the highest prevelance 30.8%.



Table (2) shows the no. and % of dogs infected with various parasites.

| No. of infected dogs | parasites eggs spices | % |
|----------------------|-----------------------|-------|
| 4 | Dipylipidum caninum | 28.6% |
| 3 | Toxocara spp. | 21.4% |
| 1 | Taenia spp. | 7.1% |
| 1 | Echinococcus spp. | 7.1% |
| 3 | Isospora spp. | 21.4% |
| 1 | Mesocestoides spp. | 7.1% |
| 1 | Strongyloides spp. | 7.1% |

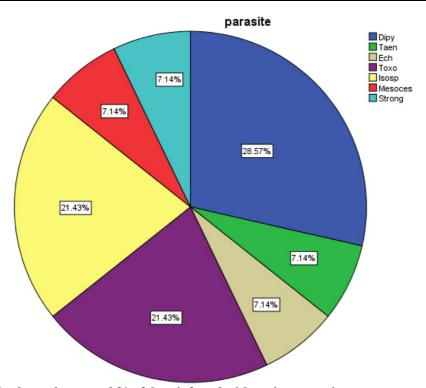

Fig. (6): shows the no. and % of dogs infected with various parasites.

Discussion

Mixed dog parasitic infection 100% up to 3 parasites was noticed in our study for the 5 positive cases, this result agree with findings of Eslami etal., (2010) who revealed that Mixed infection was the rule and 40 dogs (80%) harbored more than one species of helminth; but disagreed with Ho etal., (2006) who found, Of the 63 infected dogs, 11 were found to have a mixed infection of two different species of parasites; And with Rodríguez-Vivas etal., (2011) $^{(22)}$ who found Mixed infection caused by two or three zoonotic parasites were discovered in 21.3% (30/130) and 3.1% (4/130), respectively.

No. of *Dipylipidum caninum* were found in 4 out of 5 mixed infection positive cases (28.6%), this high prevalence probably because of the wide spread of the intermediate host dog Fleas.

Taenia spp., Echinococcus spp. and Mesocestoides spp., were found in 1 out of 5 positive cases with 7.1% prevalences for each parasite, the causes may be, for Taenia spp. low prevalence probably due to lack of different species of the intermediate host for this parasite; And according to Echinococcus spp. low prevalence may be due to that dogs are seldom found sheep carcasses can feed on, that considers as intermediate host.

Toxocara spp. were found in 3 out of 5 positive cases (21.4%) from the population of internal parasite in dog intestine of Diyala province due to the close breeding of dogs and may be to trans placental and trans mammary from mother.

According to high prevalence *Isospora spp.* organisms(coccidia), may be due to that the puppy is frequently exposed to its mother's feces and if the mother is shedding the infective cysts in her feces then the young animals will likely ingest them and coccidia will develop within their intestines; therefore, *isospora* found in 21.4% and more in puppies ≥ 6 months of age than older dogs.

Our results concerning, *Toxocara spp.* and *Dipylipidum caninum* agree with results of Tarish etal.,(1986) in Baghdad for the high prevalence of *Dipylipidum caninum* and *Toxocara spp.* and for low prevalence of *Mesocestoides spp.* and *Strongyloides spp.*; but disagree with same author Tarish etal.,(1986) by



the low prevalence of our finding for *Taenia spp.*, and *Echinococcus spp.* This could be to geographical, climatic, host - parasite relationship beside those probably certain specific causes explained for each parasite above.

The most parasite eggs are difficult to diagnosed in this study and might be agreed with Jahangir etal., (2013), Who stated that, Most cestode's eggs are similar; therefore, genus and species of the parasites could not be diagnosed by studying on feces of dogs.

Conclusion

- 1. The presence of zoonotic intestinal parasites such as *Toxocara spp.* and *Taenia/Echinococcus spp* indicates the need for control programs to minimize the risk of transmission of zoonotic disease, particularly Cystic Echinococcosis, Alveolar Echinococcosis, Visceral Larva Migrans, and Ocular Larva Migrans to people living in these areas of Diyala Province.
- 2. More investigations research needs for scan canine, feline zoonotic parasitic infections in Diyala Province.

Acknowledgment

Thanks for veterinary doctors of Vet. service of Baquba , Diyala province , particularly Dr.Omar Kamal Mostafa.

References

- 1. Beaver, P.C.; Clifton J.R. and CUPP, E.W. 1984. clinical parasitology $.9^{th}$ ed. Lea and Febiger ,Philadelphia , USA. PP.320-322.
- 2. Beugnet, F.; Guillot, J.; Polack, B.and Chermette, R. 2000. Survey of dogs and cats gastro-intestinal parasites in Paris region. Revue Med. Vet. 151:443–446 (in French).
- 3. Bowman, D.D., 2009. Georgis' parasitology for Veterinarians. 9 ed. W.B. Saunder Elsevier, St. Louis, pp.1040.
- 4. Dalimi, A. and Mobedi, I.1992. Helminth parasites of carnivorus. Med. Parasitol., 68: 395-397.
- 5. Despommier, D. 2003. Toxocariasis: Clinical aspects, epidemiology, medical ecology, and molecular aspects. Clin. Microbiol. Rev. 16(2): 265–272.
- 6. Egui'a-Aguilara, P.; Cruz-Reyesb, A. and Marti'nez-Mayac, J.J. 2005. Ecological analysis and description of the intestinal helminths present in dogs in Mexico City. Vet. Paras. 127:139–146
- 7. Eslami, A.; Ranjbar-Bahadori, Sh.; Meshgi,B.; Dehghan, M. and S Bokaie. 2010. Helminth infections of stray dogs from Garmsar, Semnan Province, Central Iran. Iran.j.paras. 5(4):37-41.
- 8. Good, B.; Holland, C.V.; Taylor, M.R.; Larragy, J., Moriarty, P. and O'Regan, M. 2004. Ocular toxocariasis in schoolchildren. Clin. Infect. Dis. 39(2): 173–178.
- 9. Ho, S.Y.; Watanabe, Y.; Lee ,Y.C.; Shih, T.H.; Tu, W.J. and Ooi, H.K. 2006. Survey of gastrointestinal parasitic infections in quarantined dogs in Taiwan. J. Vet. Med. Sci. 68(1):69-70.
- 10. Hotez, P.J. 1993 .Visceral and ocular larva migrans. Semin. Neurol. 13(2): 175-179
- 11. Jahangir, A.; Khairolah A.; Mohammad H. M. and Asghar A. H. 2013. Prevalence of helminthes infection of stray dogs in Ilam Province. Journal of Paramedical Sciences (JPS) 4(2):58-61.
- 12. Jerrold A. Turner. 1962. Human dipylidiasis (dog tapeworm infection) in the United States The J. of Pediatr. 61, (5): 763-768.
- 13. Kati, J. D.; Seppo, AM. S. and Marjukka, A. 2007. *Strongyloides stercoralis* infection in a Finnish kennel. *Acta Vet. Scand.* 49:37.
- 14. Marx, C.; Lin, J.; Masruha, M.R.; Rodrigues, M.G.; da Rocha, A.J.; Vilanova, L.C. and Gabbai A.A. 2007. Toxocariasis of the CNS simulating acute disseminated encephalomyelitis. Neurology 69(8): 806–807.
- 15. Narasimham, M.V.; Panda, P.; Mohanty, I.; Sahu, S.; Padhi, S. and Dash, M. 2013. Dipylidium caninum infection in a child: a rare case report. Ind. J. Med. Microbiol. 31(1):82-4.
- 16. Rodríguez-Vivas ,RI.; Gutierrez-Ruiz, E.; Bolio-González ,ME.; Ruiz-Piña, H.; Ortega-Pacheco, A.; Reyes-Novelo, E.; Manrique-Saide, P.; Aranda-Cirerol ,F. and Lugo-Perez, JA. 2011. An epidemiological study of intestinal parasites of dogs from Yucatan, Mexico, and their risk to public health. Vector Borne Zoonotic Dis. 11(8):1141-4.
- 17. Seah, S. S. K.; Hucal, G. and Law, C. 1975. Dogs and intestinal parasites: a public health problem. Can . Med. Ass. J. vol. 112: 1191-1194.
- 18. Sharghi, N., Schantz ,P., and Hotez ,P.J. 2000. Toxocariasis: An occult cause of childhood neuropsychological deficits and asthma? Semin. in Pediatr. Infect. Dis. 11(4): 257–260.
- 19. Speare, R. 1989, Identification of species of *Strongyloides*. In Strongyloidiasis a major roundworm infection of man, D.I. Grove, ed. London: Taylor and Francis, pp. 11–84.
- 20. Stewart, J.M.; Cubillan, L.D., and Cunningham, E.T. Jr. 2005. Prevalence, clinical features, and causes of vision loss among patients with ocular toxocariasis. Retina 25(8): 1005–1013.



- 21. Tarish, J.H.; Al-Saqur, I.M.; Al-Abbassy, S.N. and Kadhim ,F.S. 1986. The prevalence of parasitic helminths in stray dogs in the Baghdad area, Iraq. Ann. Trop. Med. Parasitol. 80(3):329-31.
- 22. Urquhart, G.M.; Armour, J.L. , Duncan, A.M. and Dunn, F.W. 1996. Veterinary Parasitology .Churchill Living stone Inc., New York, pp: 286 .
- 23. Zeibig, E. A. 1997. Clinical parasitology: A practical approach. W.B. Saunders Co., Philadelphia: 325 pp.
- 24. Zhang, W.; Ross, A. G. and McManus, D. P. 2008., Mechanisms of immunity in hydatid disease: implications for vaccine development. The J. of Immun., 181, (10):pp. 6679–6685.

" عزل الطفيليات الداخلية من الكلاب السانبة في مدينة بعقوبة , محافظة ديالى " أ.م.د. رعد حمودي حسون فرع الاحياء المجهرية , كلية الطب البيطري , جامعة ديالى .

:ألخلاصة

أجريت الدراسة لغرض التحقق من انتشار الطفيليات ألداخليه في أمعاء الكلاب في محافظة ديالى خلال الفترة الواقعة من من شباط ولغاية أبريل 2013 عينة براز جُمعت من الكلاب السانبه من مناطق مختلفة في محافظة ديالى , وأُجريت عليها اختبارات التطويف , الترسيب . لسنة 2013 . سجلت نسبة الانتشار الكلية للطفيليات 6.6%. والفحص المباشر بالمجهر بالمجهر المناشر الكلية للطفيليات للأنواع Dipylipidium caninum , Toxocara spp. , Taenia spp. Isospora spp. بنسب مختلفة . كانت نسبة 3.33% انتشار العدوى في الكلاب الصغيرة بعمر (1.56 أشهر) أكثر من الكلاب الكبيرة بعمر (1.58 أشهر) والتي نسبتها حوالي 1.58 أشهر) والتي نسبتها حوالي 1.59 أشهر) والتي نسبتها حوالي 1.59 أشهر)

The IISTE is a pioneer in the Open-Access hosting service and academic event management. The aim of the firm is Accelerating Global Knowledge Sharing.

More information about the firm can be found on the homepage: http://www.iiste.org

CALL FOR JOURNAL PAPERS

There are more than 30 peer-reviewed academic journals hosted under the hosting platform.

Prospective authors of journals can find the submission instruction on the following page: http://www.iiste.org/journals/ All the journals articles are available online to the readers all over the world without financial, legal, or technical barriers other than those inseparable from gaining access to the internet itself. Paper version of the journals is also available upon request of readers and authors.

MORE RESOURCES

Book publication information: http://www.iiste.org/book/

IISTE Knowledge Sharing Partners

EBSCO, Index Copernicus, Ulrich's Periodicals Directory, JournalTOCS, PKP Open Archives Harvester, Bielefeld Academic Search Engine, Elektronische Zeitschriftenbibliothek EZB, Open J-Gate, OCLC WorldCat, Universe Digtial Library, NewJour, Google Scholar

























